Answers

Artery

Fibrous tissue

Endothelium

Lumen

Smooth muscle and elastic tissue
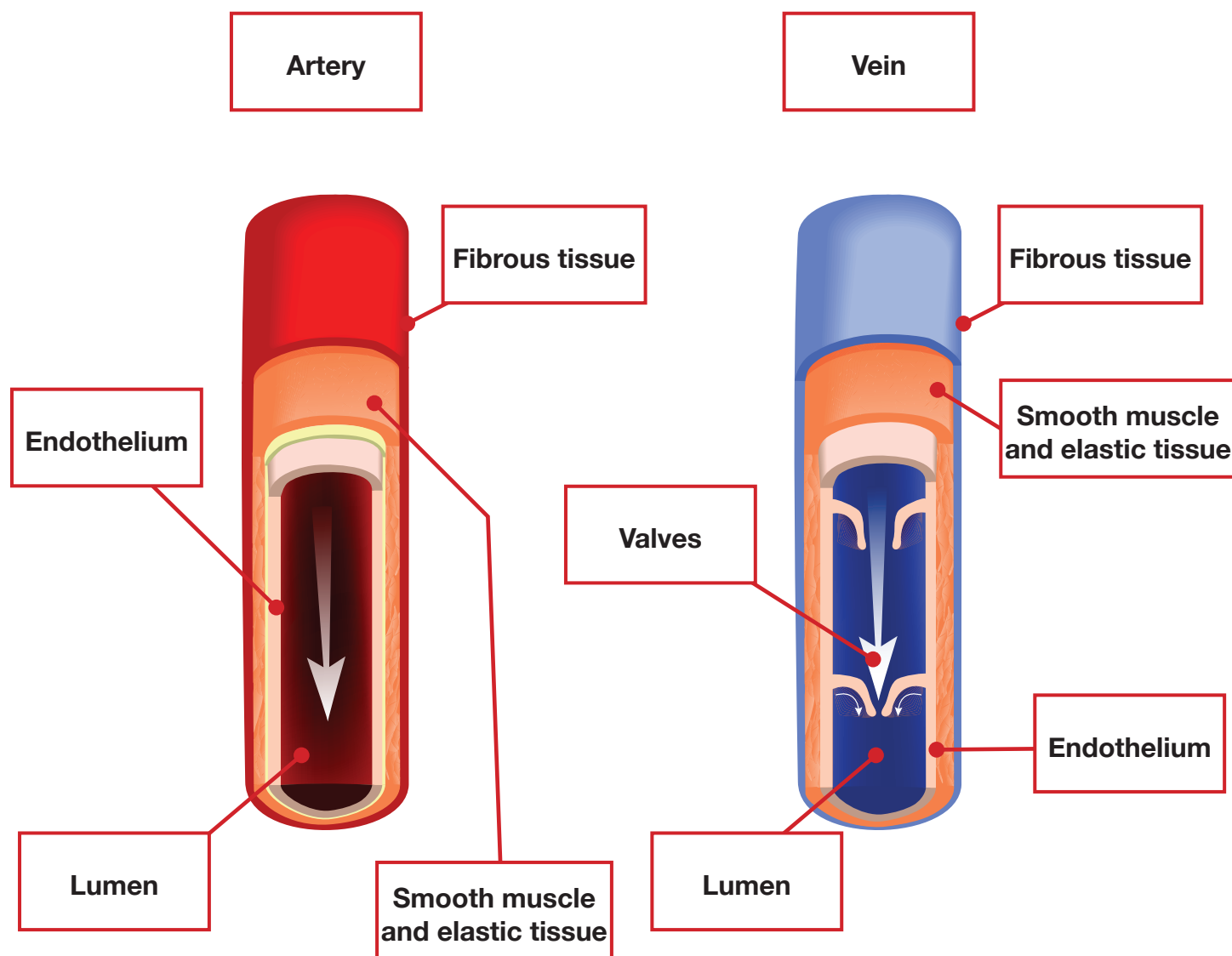
Vein

Fibrous tissue

Smooth muscle and elastic tissue

Valves

Endothelium

Lumen

• Developed by Madeleine Cox